Full Length Standing AP and Lateral View X-ray Positions

Full Length Standing Anteroposterior (AP) View X-ray Position

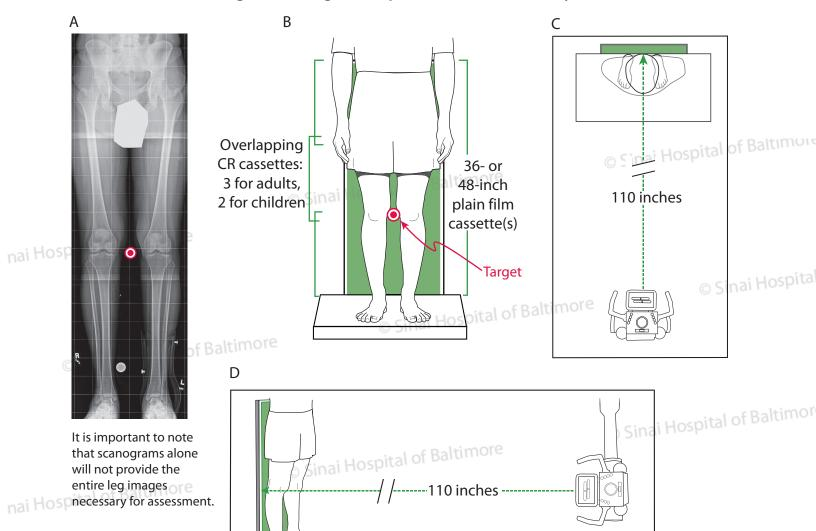

Example of a well-positioned full length standing AP view x-ray: This x-ray study includes both legs from the pelvis to the ankle on one film. Both lower extremities are oriented with each patella facing forward and with each knee maximally extended. A magnification marker is positioned next to the tibia (A).

The central be A and B) and film cassette of Note that the and the x-ray (D). If necessal

The central beam is aimed between the knees (red circle, A and B) and is perpendicular to the cassette (C). A plain film cassette or overlapping CR cassettes can be used (B). Note that the central beam is perpendicular to the casette and the x-ray beam is aimed at the level of the knee joint (D). If necessary, blocks should be used to level the pelvis.

© Sinai Hospital of Baltimore

